

A family with upper limb malformations and dyspnoea – the Holt-Oram syndrome

Nikesh Raj Shrestha^a, Stéphane Cook^b

^a B. P. Koirala Institute of Health Sciences, Dharan, Koshi, Nepal

^b University & Hospital Fribourg, Switzerland

Case report

A 16-year-old male presented at our outpatient clinic with palpitations and worsening dyspnoea during the preceding five days. He had been complaining of dyspnoea since he was eight and had a history of recurrent respiratory infections. Physical examination revealed small upper limb, hands with absent or triphalangeal thumbs, hypoplasia of pectoralis major muscle and

pectus excavatum (fig. 1 and 2). Cardiac auscultation demonstrated grade 3 midsystolic murmur over pulmonary area (due to increased pulmonary blood flow) with widely split and fixed S2. Sinus bradycardia, first-degree atrio-ventricular block and right bundle branch block were present. Transthoracic echocardiography revealed ostium secundum atrial septal defect (ASD) with dilated right cavities (fig. 3). His mother and younger brother accompanied him and possessed simi-

Figure 1

The patients hands with absent or triphalangeal thumbs.



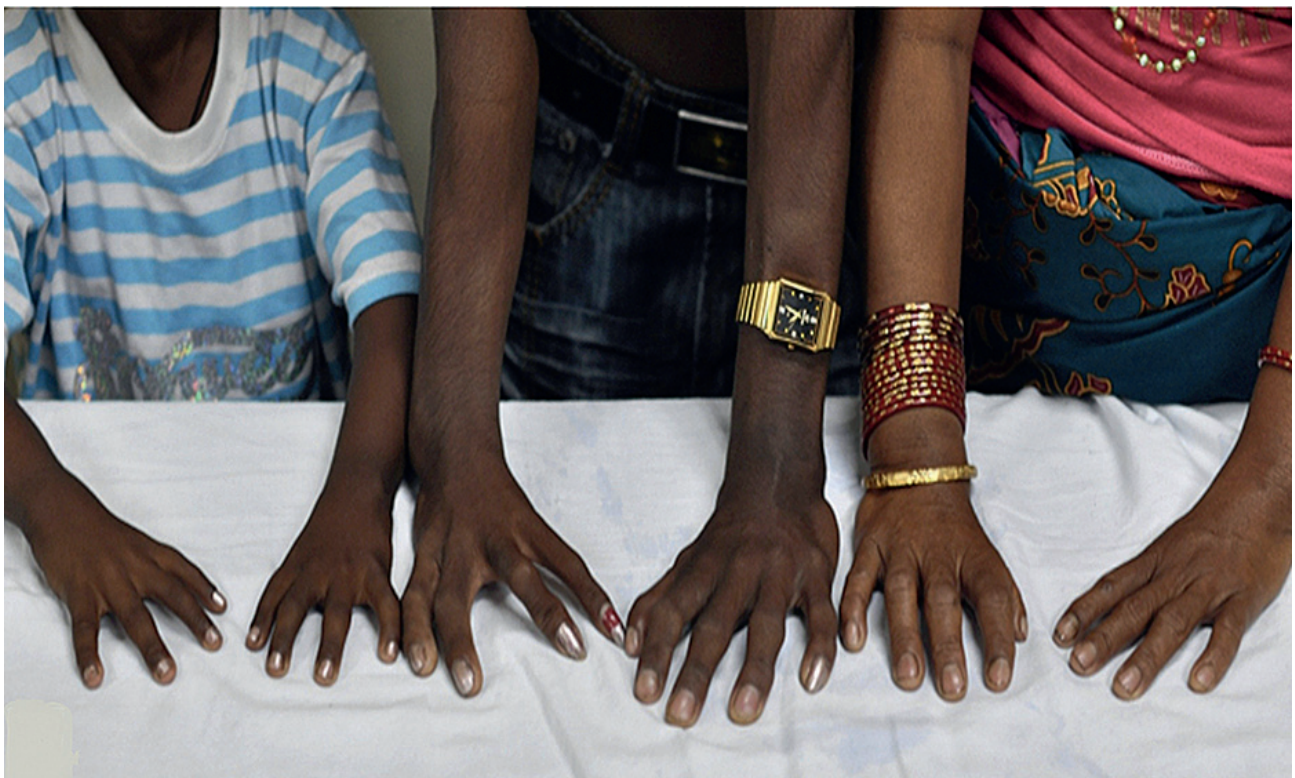

Funding / potential competing interests:

No financial support and no other potential conflict of interest relevant to this article were reported.

Correspondence:

Dr. Nikesh Raj Shrestha, MD, FESC
Cardiology Division
Department of Internal Medicine
B.P. Koirala Institute of Health Sciences
NP-Dharan
Nepal
nikeshmd[at]gmail.com

lar bone anomalies. Transthoracic echocardiography was therefore also performed in these relatives and also revealed ostium secundum ASDs.

Association of abnormalities in the upper limb together with presence of ostium secundum ASD is pathognomonic of Holt-Oram syndrome (HOS). HOS was initially described in 1960 by M. Holt and S. Oram

and is an autosomal dominant syndrome in which mutations in the *TBX5* gene in the long arm of chromosome 12 accounted for various skeletal and cardiovascular abnormalities. However, we were not able to perform the mutation analysis in these patients as it is currently not available in Nepal.

Figure 2

Hypoplasia of pectoralis major muscle and pectus excavatum.



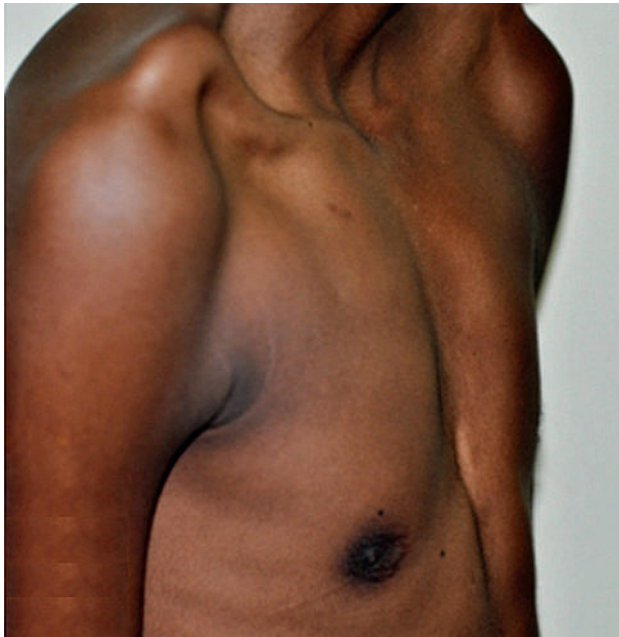

Figure 3

Transthoracic echocardiography revealed ostium secundum atrial septal defect (ASD) with dilated right cavities.

